UK RADIOLOGICAL AND RADIATION ONCOLOGY CONGRESS







INTRODUCTION

Axillary lymph node dissection has been standard management of the involved axilla in invasive breast cancer with the rates of arm lymphoedema of up to 30%. 56 However there is growing evidence that there is need to minimise the overtreatment of the minimally involved malignant axilla. 2 3 4 Consensus statements have stated that the axillary management of sentinel lymph node-positive disease can be adjuvant axillary radiotherapy. 1

AIM

This audit aims are

- to see if axillary radiotherapy reduces the complication rate
- to see the rate of axillary recurrence following radiotherapy.

METHOD

A 2 year audit of axillary radiotherapy for breast cancer patients was conducted at Shrewsbury and Telford NHS Trust between March2015 and March 2017. Inclusion criteria was axillary radiotherapy alone or axillary radiotherapy with supraclavicular fossa (SCF) radiotherapy. Nodal volumes were contoured in accordance with RTOG atlas. Clinical Portal review for complications following treatment: arm lymphoedema, brachial plexus toxicity, shoulder problems, and axillary recurrence.

REGIONAL NODAL CONTOURING						
Supra- clavicular	Caudal to the cricoid cartilage	Junction of brachioceph axillary vns./ caudal edge clavicle head ^a	Sternocleido mastoid (SCM) muscle (m.)	Anterior aspect of the scalene m.	<u>Cranial:</u> lateral edge of SCM m. <u>Caudal:</u> junction 1 st rib- clavicle	Excludes thyroid and trachea
Axilla- Level I	Axillary vessels cross lateral edge of Pec. Minor m.	Pectoralis (Pec.) major muscle insert into ribs ^b	Plane defined by: anterior surface of Pec. Maj. m. and Lat. Dorsi m.	Anterior surface of subscapularis m.	Medial border of lat. dorsi m.	Lateral border of Pec. minor m.
Axilla- level II	Axillary vessels cross medial edge of Pec. Minor m.	Axillary vessels cross lateral edge of Pec. Minor m.	Anterior surface Pec. Minor m.	Ribs and intercostal muscles	Lateral border of Pec. Minor m.	Medial border of Pec. Minor m.
Axilla- level III	Pec. Minor m. insert on cricoid	Axillary vessels cross medial edge of Pec. Minor m. ^{d.}	Posterior surface Pec. Major m.	Ribs and intercostal muscles	Medial border of Pec. Minor m.	Thoracic inlet
Internal mammary	Superior aspect of the medial 1 st rib.	Cranial aspect of the 4 th rib	_ e.	_ C .	_ e.	_ e.

Contact Information: Blossom Lake Shrewsbury & Telford NHS Trust blossom.lake@sath.nhs.uk

Axillary radiotherapy for breast cancer minimises overtreatment and has a low complication rate

- B.LAKE ¹ S.KHANDURI ² G.WARDLE¹ A.WELSH¹ and L.PETTIT¹ 1 Shrewsbury & Telford NHS Trust
- 2 Clatterbridge Cancer Centre NHS Foundation Trust

RESULTS

182 patients had adjuvant radiotherapy to axilla or supraclavicular fossa (SCF) as treatment for breast cancer. 83 patients had axillary radiotherapy +/- SCF radiotherapy, 15 patients (axilla and SCF) and 68 patients (axilla alone). 99 patients had SCF alone and were excluded.

Site of Radiotherapy

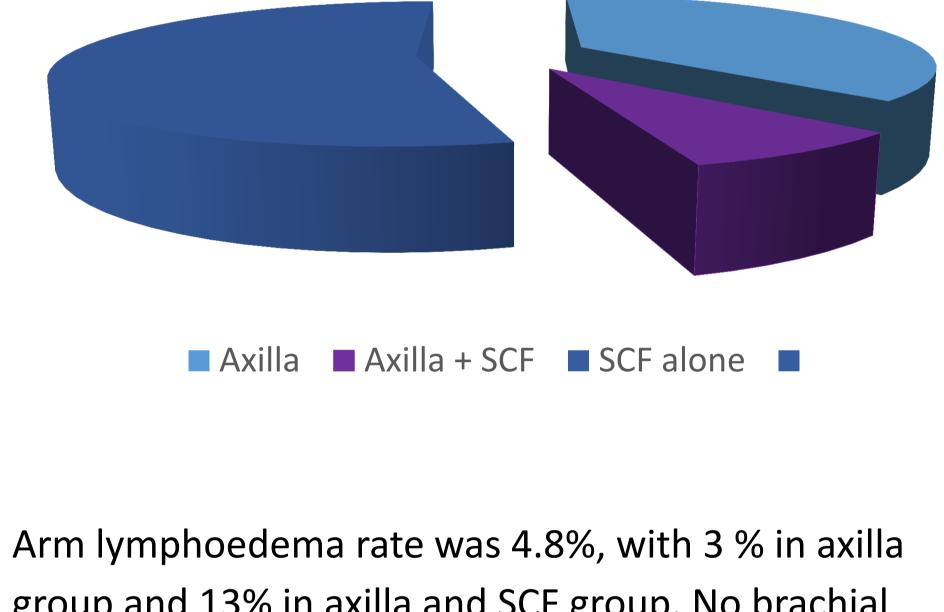

group and 13% in axilla and SCF group. No brachial plexus toxicities were reported. Shoulder dysfunction rate was 1.2%. Axillary recurrence rate was 1.2%. Results are preliminary as data collection and followup is on-going.

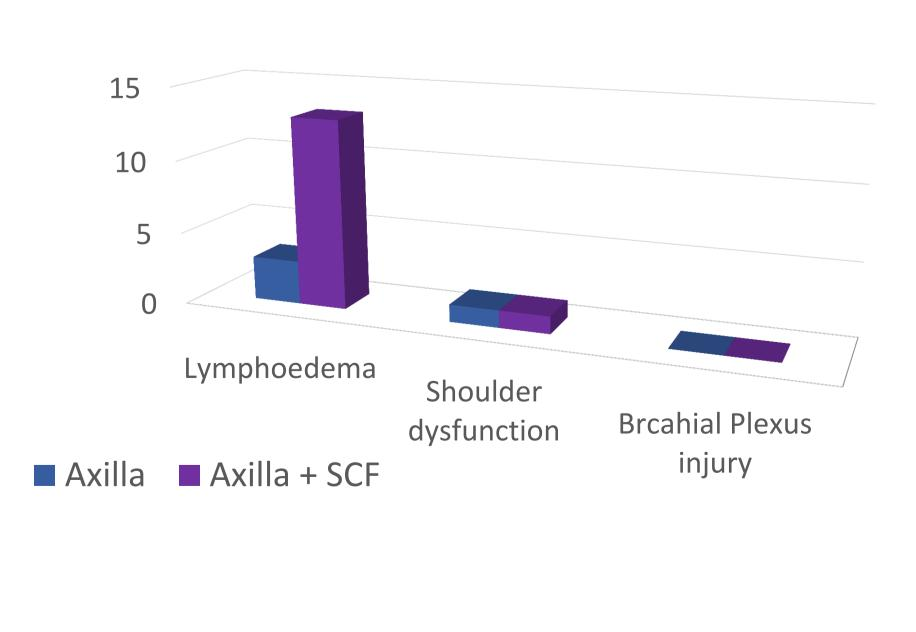

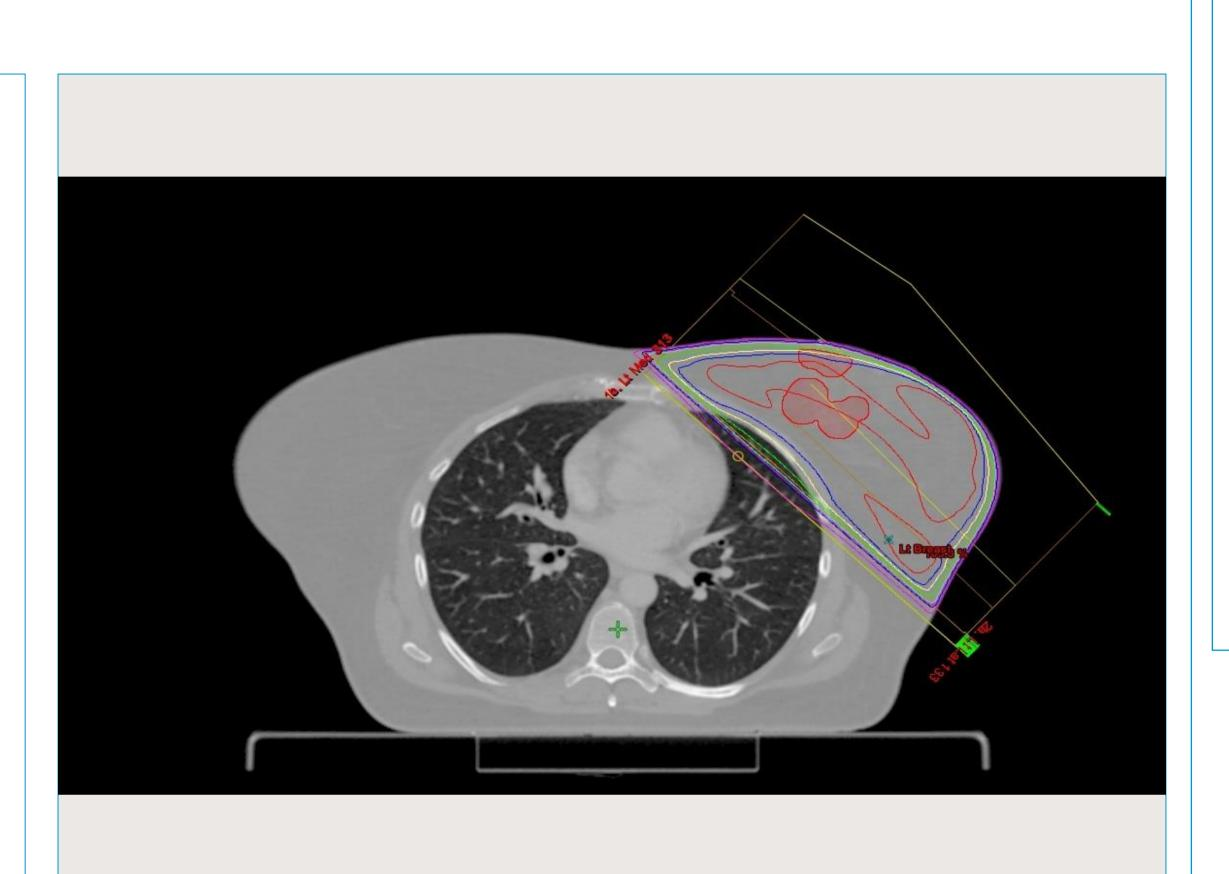

Planning CT slice showing radiation isodoses used to treat Breast Cancer

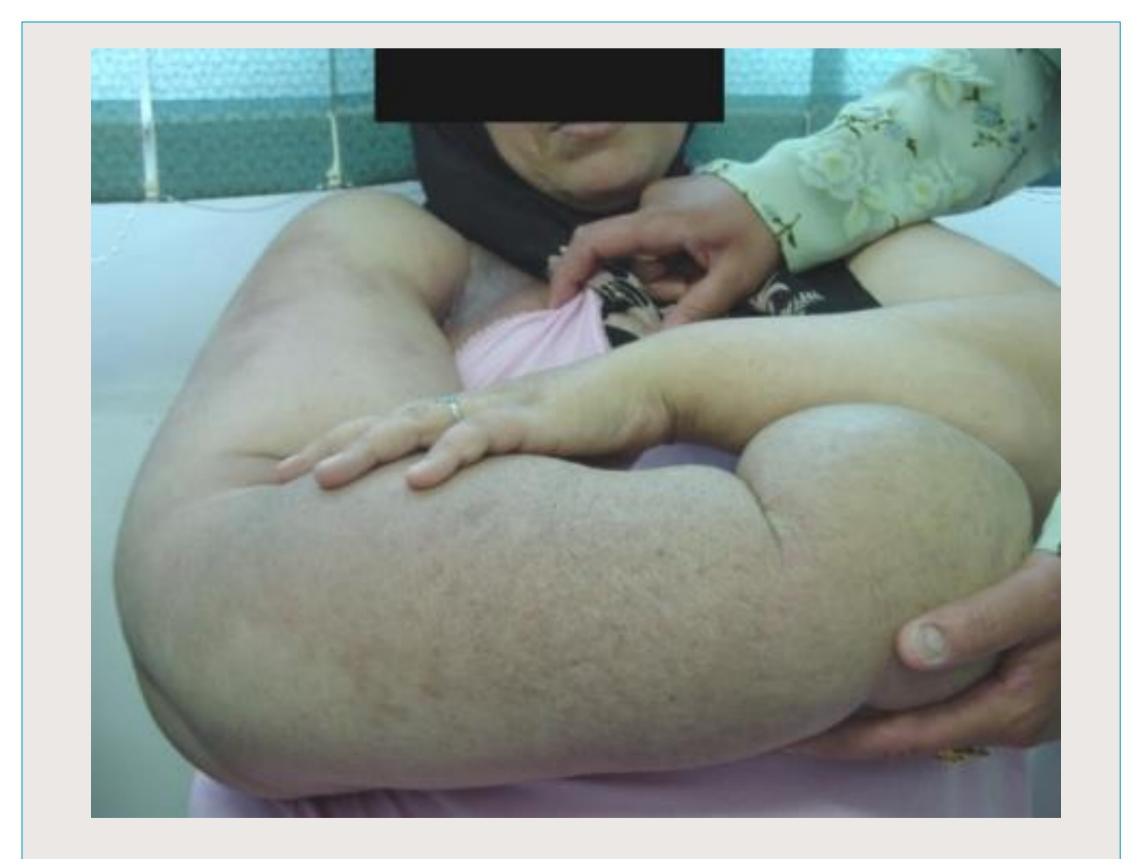

Arm Lymphoedema in Breast cancer patient following Axillary Node Clearance.

The Shrewsbury and Telford Hospital

CONCLUSIONS

Axillary radiotherapy as adjuvant treatment for breast cancer is safe with a minimal complication rate and reduces the sequelae of arm lymphoedema.

REFERENCES

1. Association of Breast Surgery (2015) Management of the Malignant Axilla in Early **Breast Cancer**

2. ASCO Guidelines (2016) Sentinel Lymph Node Biopsy for Patients With Early-Stage Breast Cancer Update

3. Donker M et al (2014)Radiotherapy or surgery of the axilla after a positive sentinel node in breast cancer (EORTC 10981-22023 AMAROS): a randomised, multicentre, openlabel, phase 3 non-inferiority trial Lancet 15(12):1303-1310

4. Giuliano AE et al (2011) Axillary dissection vs no axillary dissection in women with invasive breast cancer and sentinel node metastasis: a randomized clinical trial. JAMA 305(6): 569-575 5. NICE guidelines [CG80] (2009) Early and locally advanced breast cancer: Diagnosis and treatment

6. Tsai RJ et al (2009) The risk of developing arm lymphedema among breast cancer survivors: a meta-analysis of treatment factors Annals of Surgical Oncology 16(7):1959-72